VENAS MIEMBRO SUPERIOR



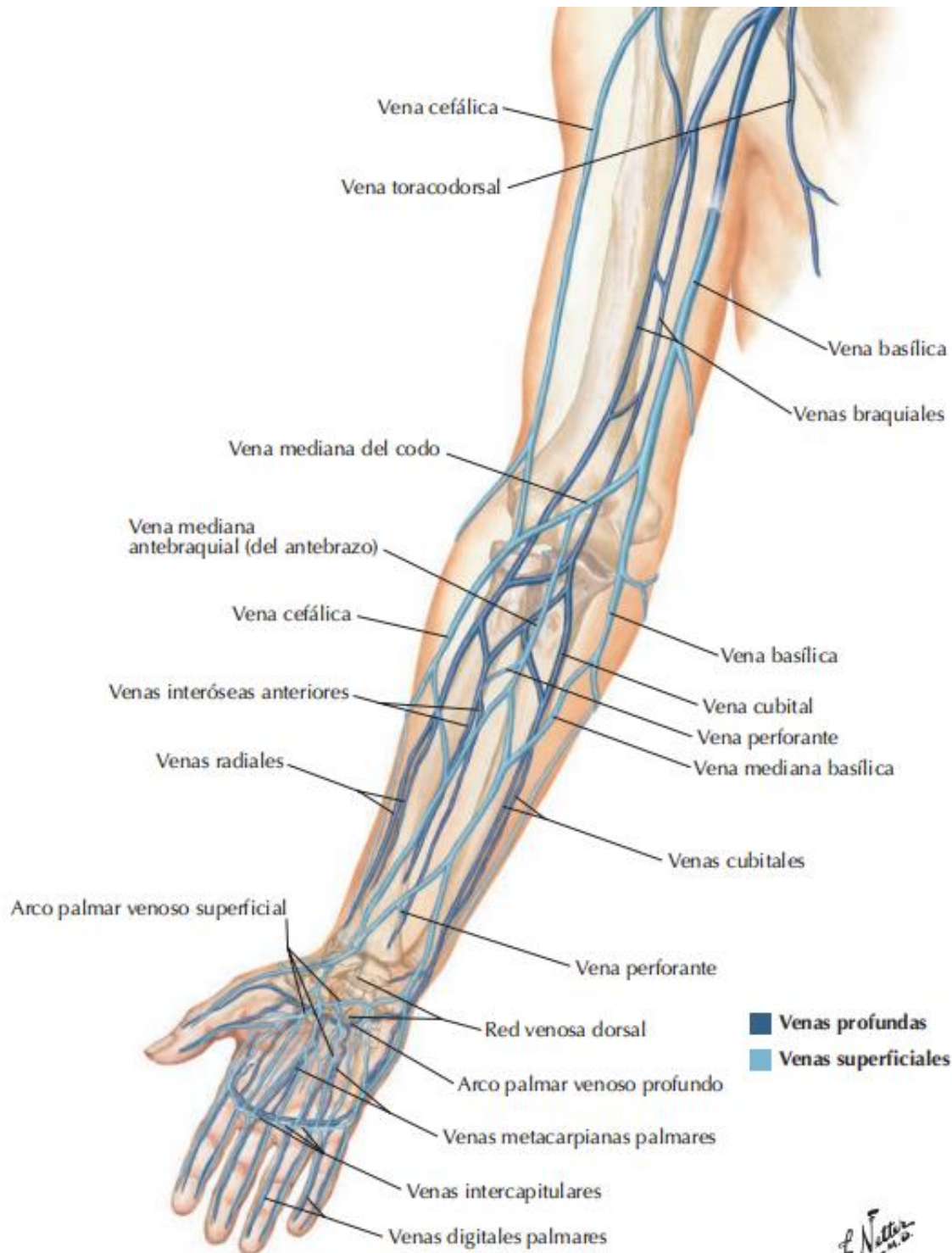

vision anterior

vision posterior





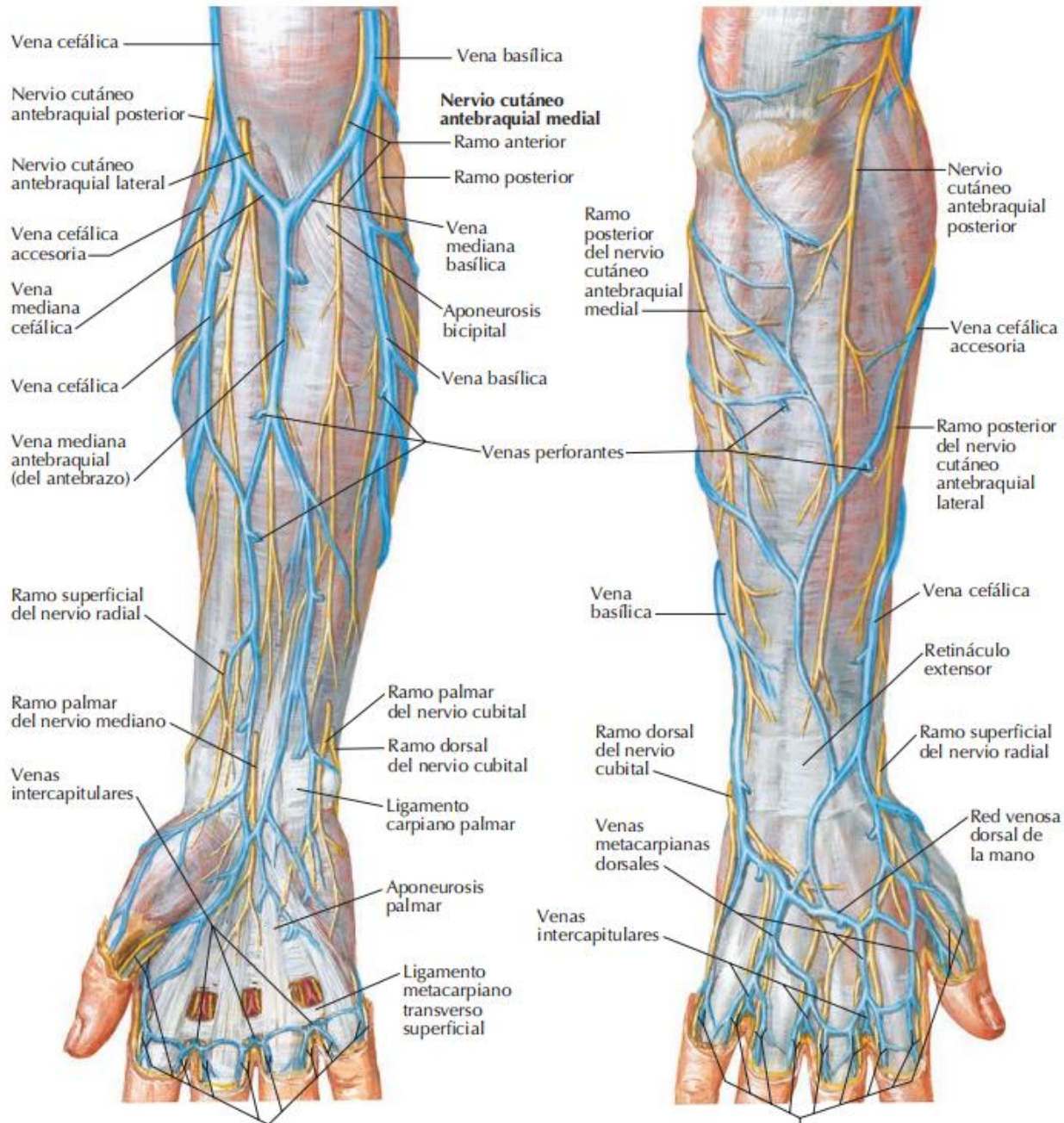

VENAS MIEMBRO INFERIOR



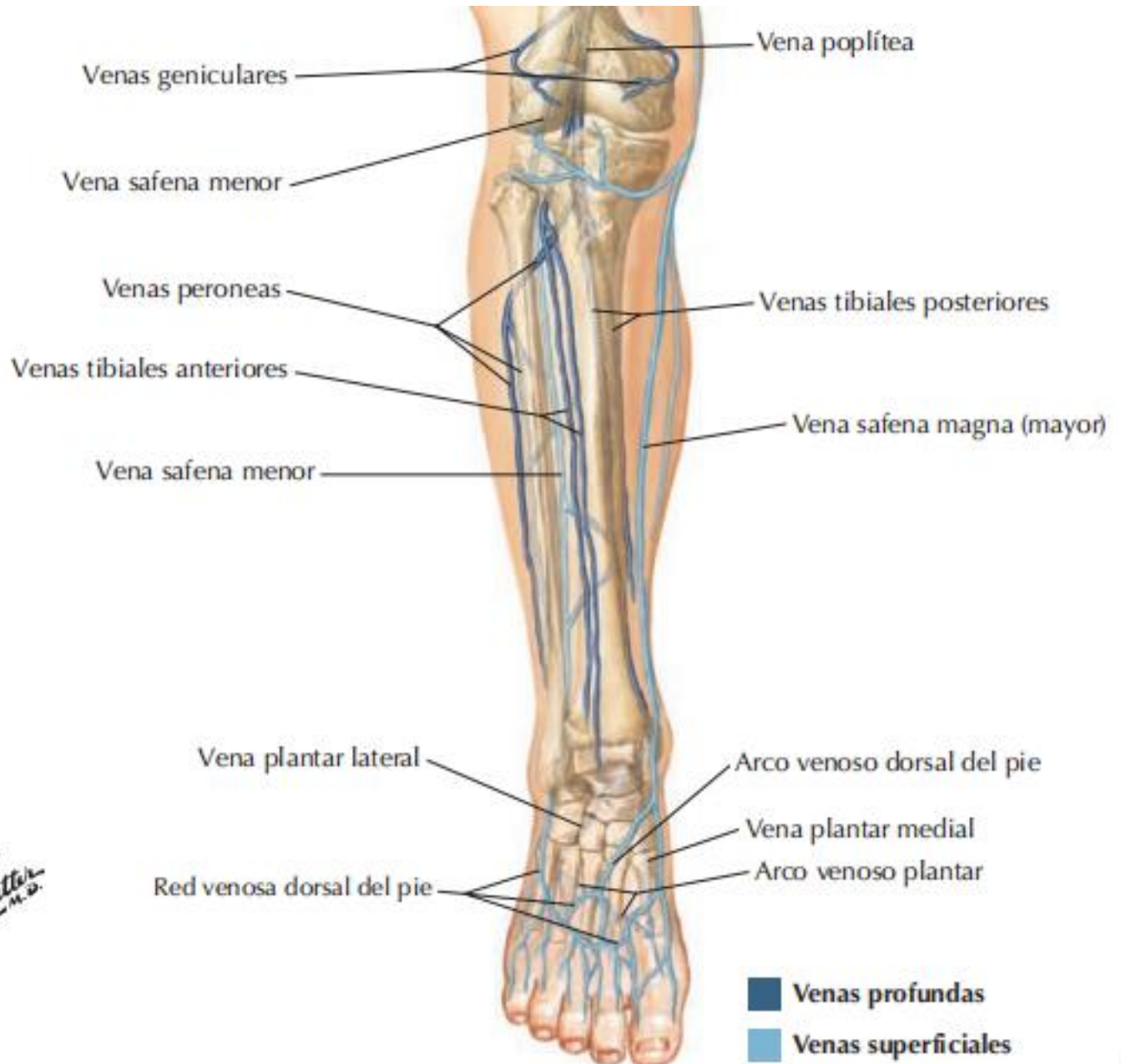

F. Natter

